PRELIMINARY EVALUATION OF METAL CONTAMINATION IN BENTHIC FISHES OF THE GULF OF TIGULLIO (NORTH-WESTERN ITALY)

<u>ANNA REBOA</u>, LUCA VIOLA, MARCO CAPELLO, LAURA CUTRONEO, GRETA VAGGE, ALBERTA MANDICH

DISTAV, UNIVERSITY OF GENOA, 2017

10th International SedNet Conference
Sediments On The Move"





HEAVY METALS

AFTER THE INTAKE, THEY COULD:

- Remain in water column
- Get adsorbed on sediment
- Taken up by aquatic fauna

- Toxicity
- Bioaccumulation tendency

WHY DANGEROUS:

 Biomagnification through the food chain



AIM OF THE STUDY

Use of fishes as biomonitors to assess the health of the aquatic ecosystem

WHY FISHES?

- Key role in aquatic ecosystem
- At the top of the food chain
- Relevant for human consumption



SAMPLING AREAS

- 1. Mouth of Gromolo Torrent (Sestri Levante)
- 2. Mouth of Entella Torrent (Chiavari)
- 3. Intermediate zone

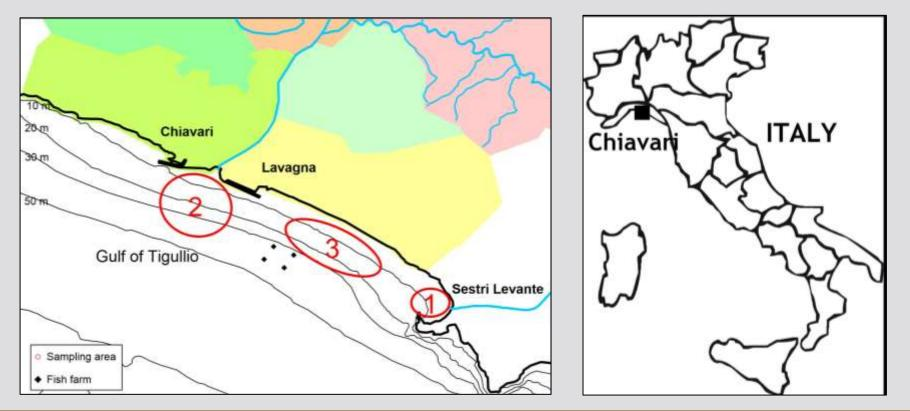

SAMPLING RESULTS

 High levels of heavy metals in bottom sediments due to humans activity: Cu, Cd, Ni, Zn, As, Cr, Pb, Hg



• **42 fishes** mainly from the following families: Labridae, Serranidae, Carangidae, Sparidae, Trachinidae, Mullidae, Scophtalmidae

HISTOPATOLOGY

A renewed tool to investigate the health status of the fishes

Main **tissues** involved in the response against environmental pollutans:

- Gills
- Liver
- Kidney

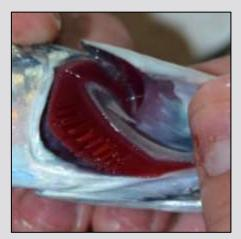

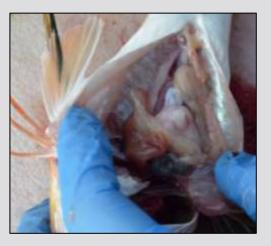

Tissues were fixed immediately and then observed in sections

GILL RESULTS

OBSERVED ENPOINTS:

- SL Hyperplasia
- SL Hypertrophy
- SL Epithelial Lifting
- Teleangectasy
- PL Hyperplasia
- PL Hemorrhage
- Parasites

- SL Shortening
- SL Fusion
- Aneurysms
- Granulocytes Infiltration
- SL Blood Vessels Congestion

GILL RESULTS

SITE CHARACTERIZATION

Site 1- Mouth of Gromolo Torrent (Sestri Levante)

- SL Blood Vessels Congestion
- SL Shortening
- SL Fusion

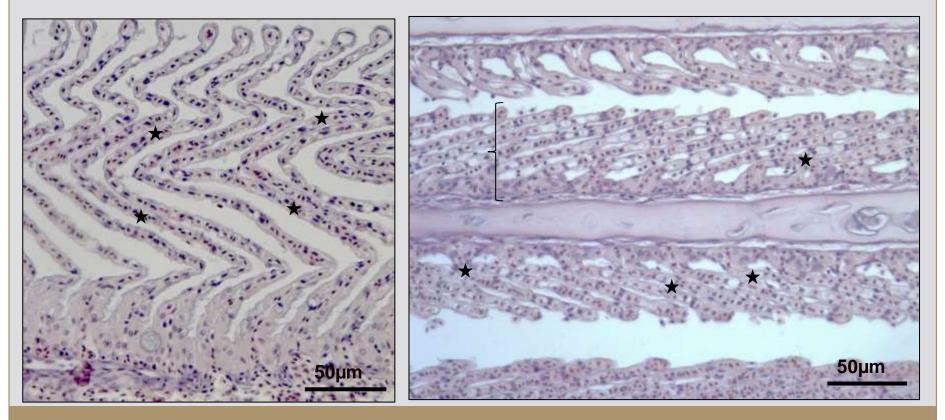

GILL RESULTS

SITE CHARACTERIZATION

Site 2- Mouth of Entella Torrent (Chiavari)

Site 3- Intermediate Zone

SL Epithelial Lifting

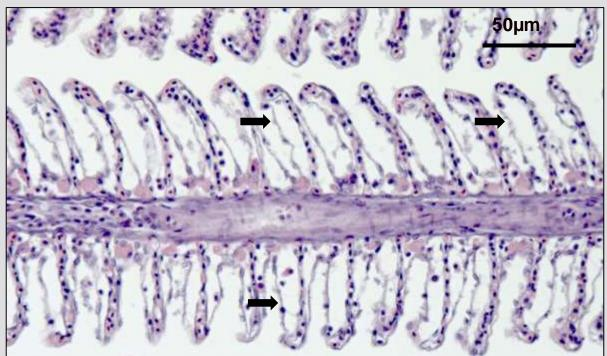

LIVER RESULTS

OBSERVED ENPOINTS:

- Lipid Accumulation
- Blood Vessels Congestion
- Granulocytes Infiltration
- Tissue Degeneration
- Loss of Cord Structure •
- Hemorrhage
- Hyalinization
- Melanomacrophage Centres
- Increase in Perivascular Connective Tissue
- Cellular Swelling

LIVER RESULTS

	Loss of Cord Structure	Blood Vessels Congestion	Hemorrhage	Hyalinization	Melanomacr ophage Centres	Granulocytes Infiltration	Tissue Degeneration
Site 1- Sestri Levante	91,7	33,3	25	33,3	66,7	16,7	91.7
Site 2- Chiavari	88,9	77,8	44,4	100	66,7	77,8	88,9
Site 3- Intermediate Zone	94,4	66,7	27,8	94,4	61,1	72,2	33,3

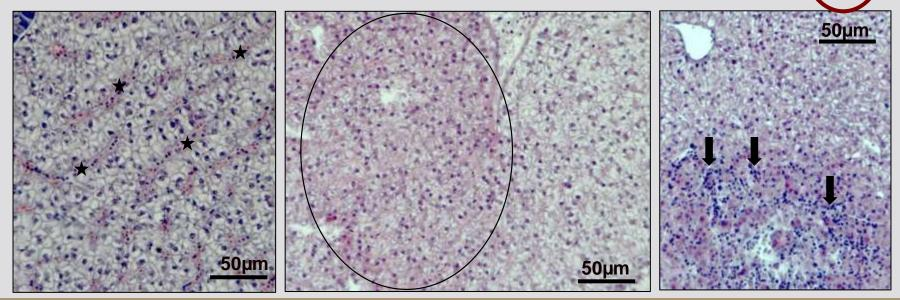

KIDNEY RESULTS

OBSERVED ENPOINTS:

- Glomerular Necrosis
- Tubular Necrosis
- Widened Bowman's Space
- Haemorrhage
- Granulocytes Infiltration

- Melanomacrophage Centres
- Tubular Lifting from Basal Membrane

KIDNEY RESULTS

SITE CHARACTERIZATION

Site 1- Mouth of Gromolo Torrent (Sestri Levante)

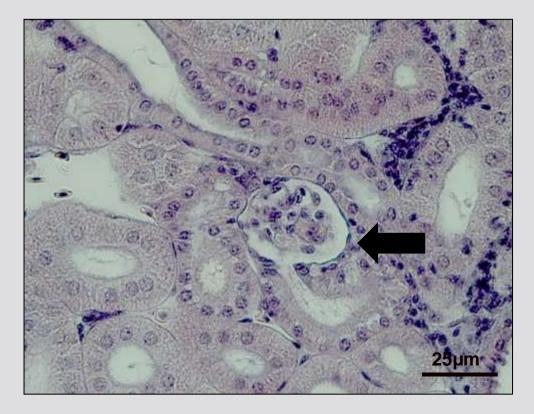

Widened Bowman's Space

KIDNEY RESULTS SITE CHARACTERIZATION

Site 2- Mouth of Entella Torrent (Chiavari)

- Tubular Lifting from Basal Membrane
- Melanomacrophage Centres

Site 3-Intermediate Zone

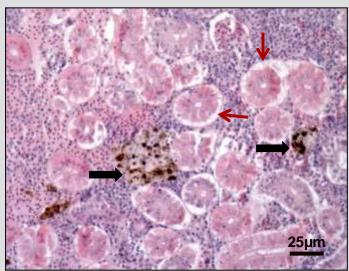

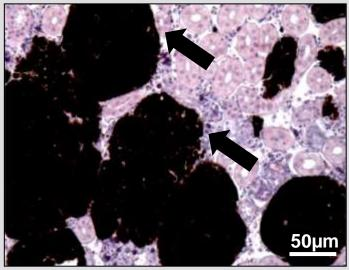

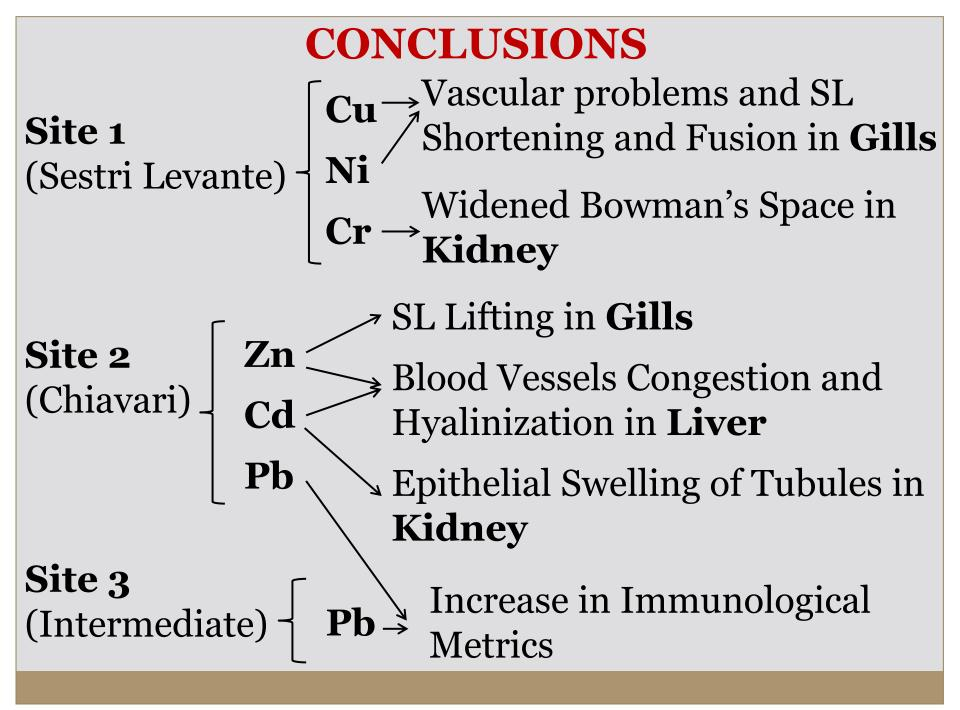

CONCLUSIONS SITE 2 – MOUTH OF ENTELLA TORRENT (CHIAVARI)

MOST DAMAGED AREA ... heavy metals and more!

- HOW TO INCREASE THE STREGHT OF THE STUDY
 - More seasons
 - Bigger Sample size
 - Same species

